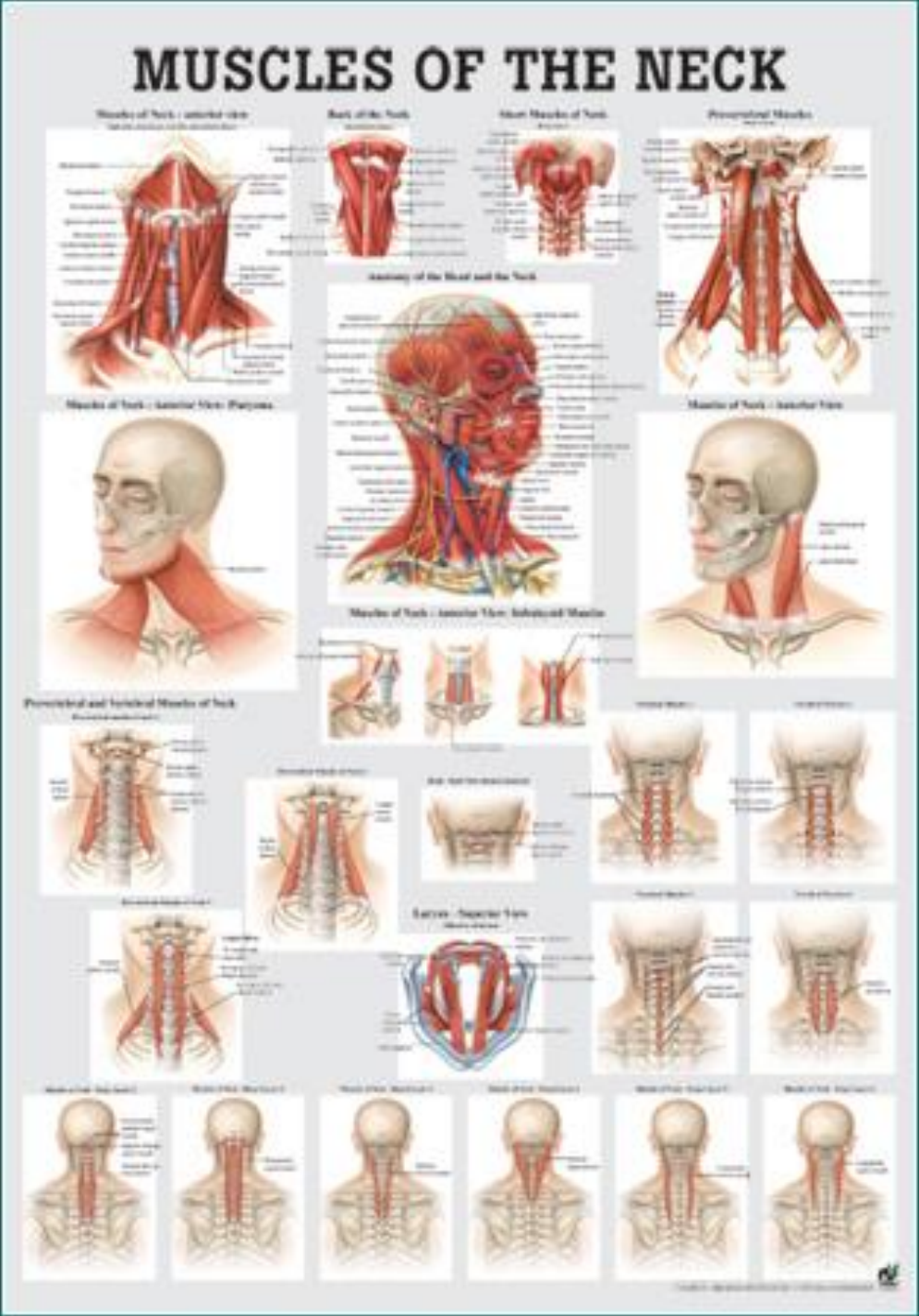


Muscles of the Neck Chart– DG024

<p>Description</p>	<p>◆ Anatomically accurate with life-like colors, these posters have been created by the very best medical artists and anatomy professors. Heat-sealed on both sides with clear plastic, they are durable and tear proof. The posters are bound with sturdy rods on the top and bottom, and a hook is included for easy hanging.</p>
<p>Details</p>	<ol style="list-style-type: none"> 1. Dimension: 20" x 28" 2. Material: gloss paper laminated with clear polyester both sides
<p>Image</p>	 <p>The image is a detailed anatomical chart titled "MUSCLES OF THE NECK". It features multiple illustrations of the neck and head muscles from various perspectives, including anterior, posterior, and lateral views. The chart is organized into several sections with labels for specific muscles and structures. Key sections include: <ul style="list-style-type: none"> Muscles of Neck - anterior view: Shows muscles like the Sternocleidomastoid, Platysma, and Infrahyoid muscles. Back of the Neck: Illustrates the deep muscles of the back of the neck, such as the Semispinalis and Semispinalis cervicis. Neck Muscles of Neck: A central section showing a lateral view of the head and neck with numerous muscles labeled. Prevertebral Muscles: Shows the muscles of the deep neck, including the Longus colli and Longus capitis. Muscles of Neck - anterior view: Pharynx: Focuses on the muscles of the pharynx and larynx. Muscles of Neck - anterior view: Infrahyoid Muscles: Shows the muscles below the hyoid bone. Muscles of Neck - anterior view: Infrahyoid Muscles: Another view of the infrahyoid muscles. Prevertebral and Vertical Muscles of Neck: Shows the muscles along the vertebral column. Deep Neck Muscles: Illustrates the deep muscles of the neck, including the Longus colli and Longus capitis. Superficial Muscles: Shows the superficial muscles of the neck. Infrahyoid Muscles: A detailed view of the infrahyoid muscles. Infrahyoid Muscles: Another view of the infrahyoid muscles. Infrahyoid Muscles: A third view of the infrahyoid muscles. Infrahyoid Muscles: A fourth view of the infrahyoid muscles. Infrahyoid Muscles: A fifth view of the infrahyoid muscles. Infrahyoid Muscles: A sixth view of the infrahyoid muscles. </p>